DENTAL MALOCCLUSION:



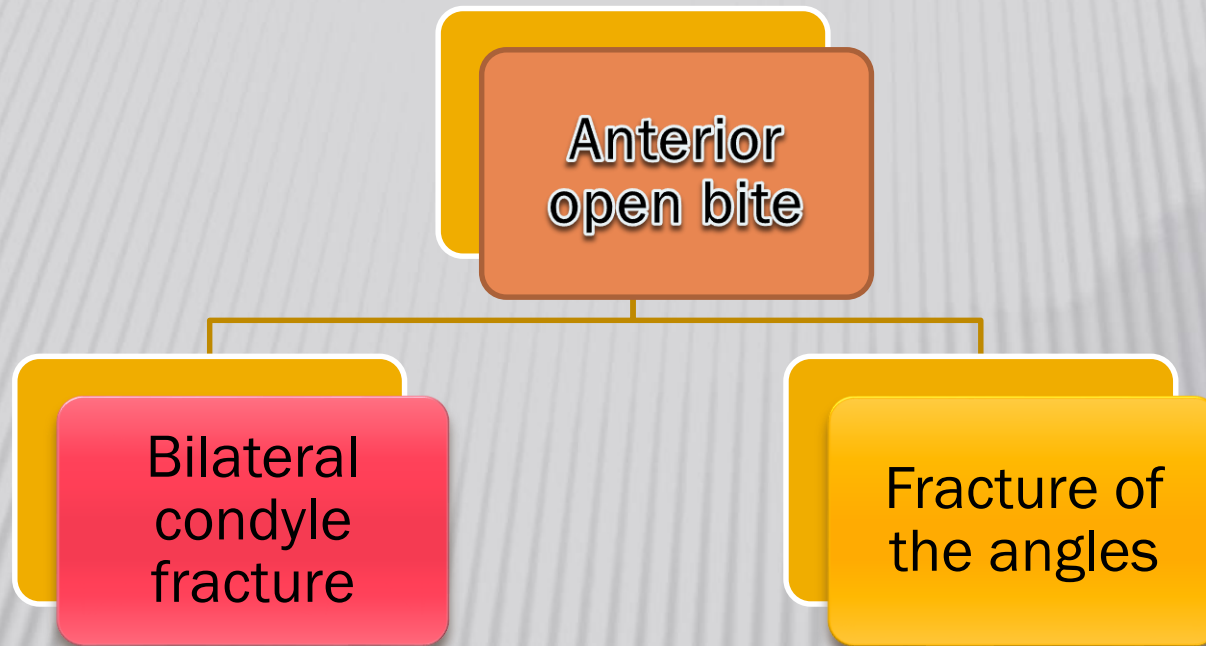

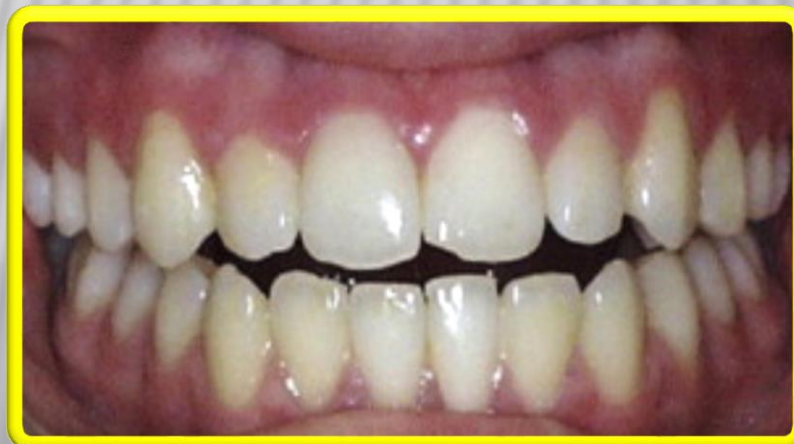

Posterior open bite

- Alveolar bone fracture
- Bilateral mandibular fracture



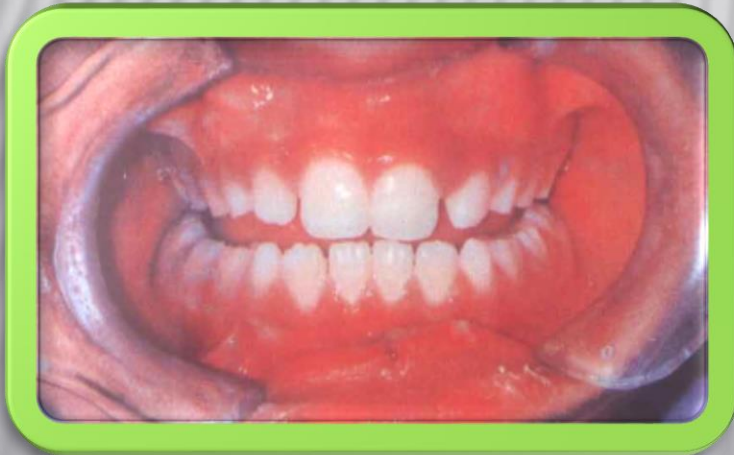

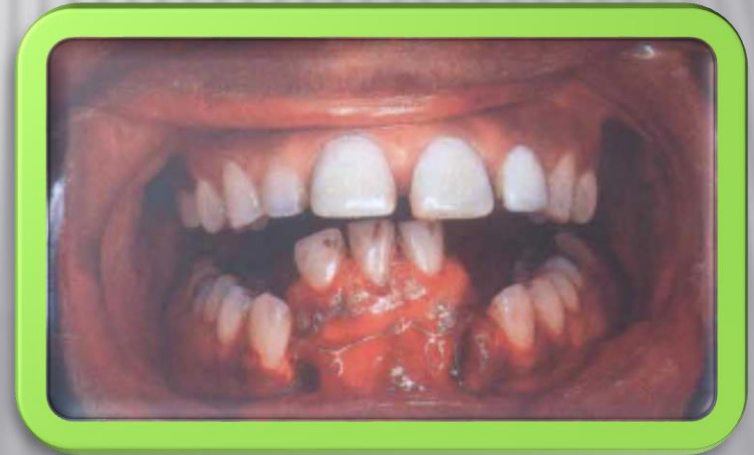

Unilateral
open bite

Angle fracture
in the same
side

Fracture in
the angle



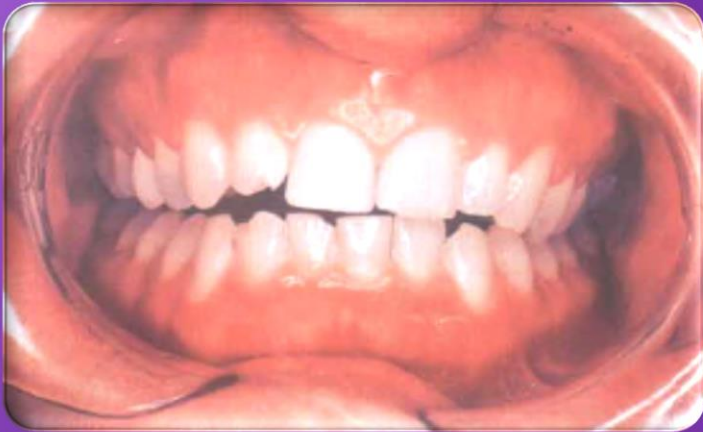

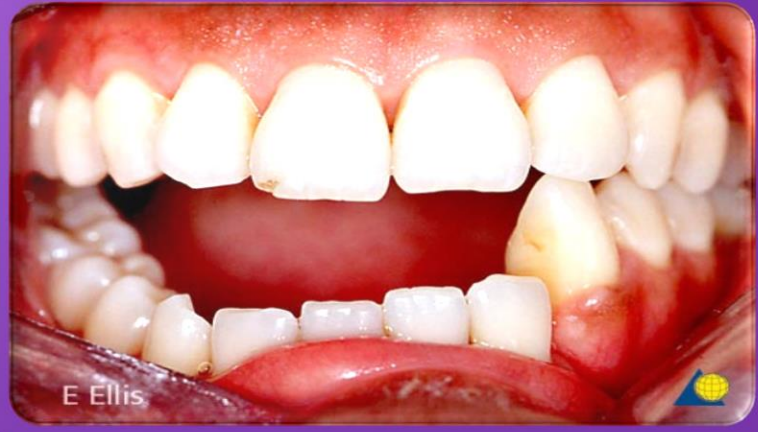

Deviation
to the
same side

Condyle
fracture



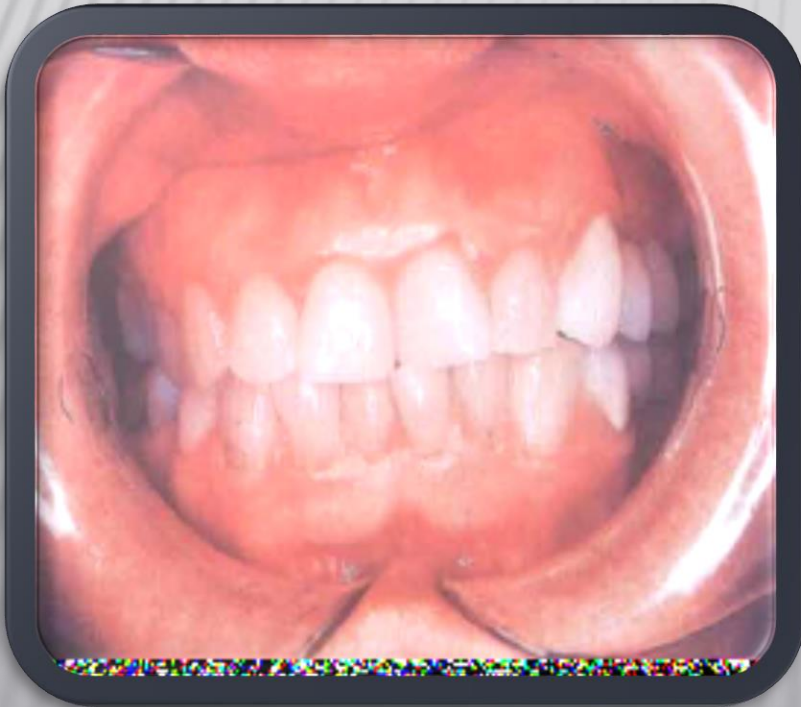

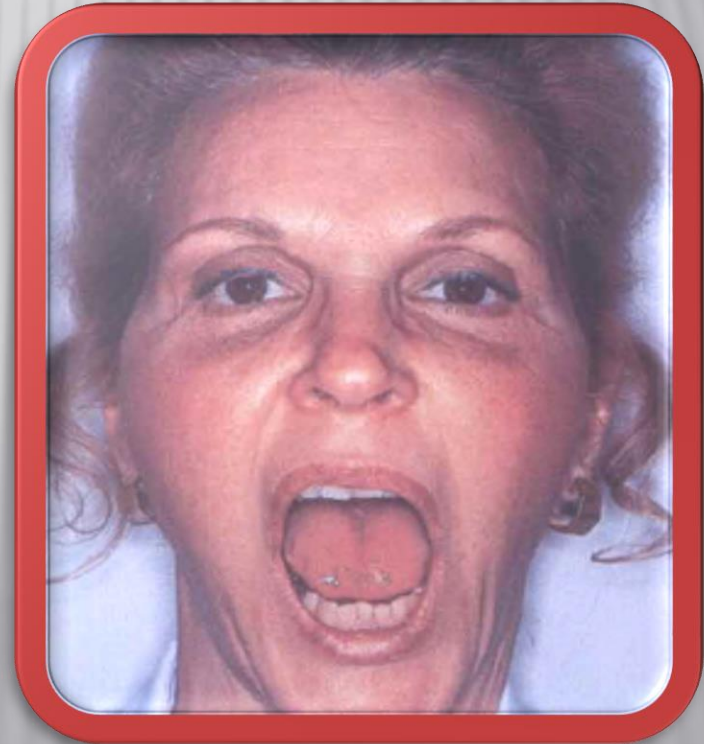

Angle and
condyle fracture

mandible protrusion •

Coronoid
impingement by
zygoma fracture

difficulty in opening •

Fracture in angle,
body, condyle
and ramus

Difficulty in closing •

Condyle fracture

Intra capsular

Extra capsular

< 5 yr
: IMF (0-2 wk)

> 5 yr
: IMF (2-4 wk)

< 5-8 yr
: IMF (0-2 wk)

> 5-8 yr

Closed treatment
Functional treatment

First: Open Reduction
If, impossible
3-6 wk IMF
+ 4 wk Functional treatment
+ 3 mo follow-up